

Fig. 1A

Spontaneous Pain

Fig. 1B

Applied Pressure Pain

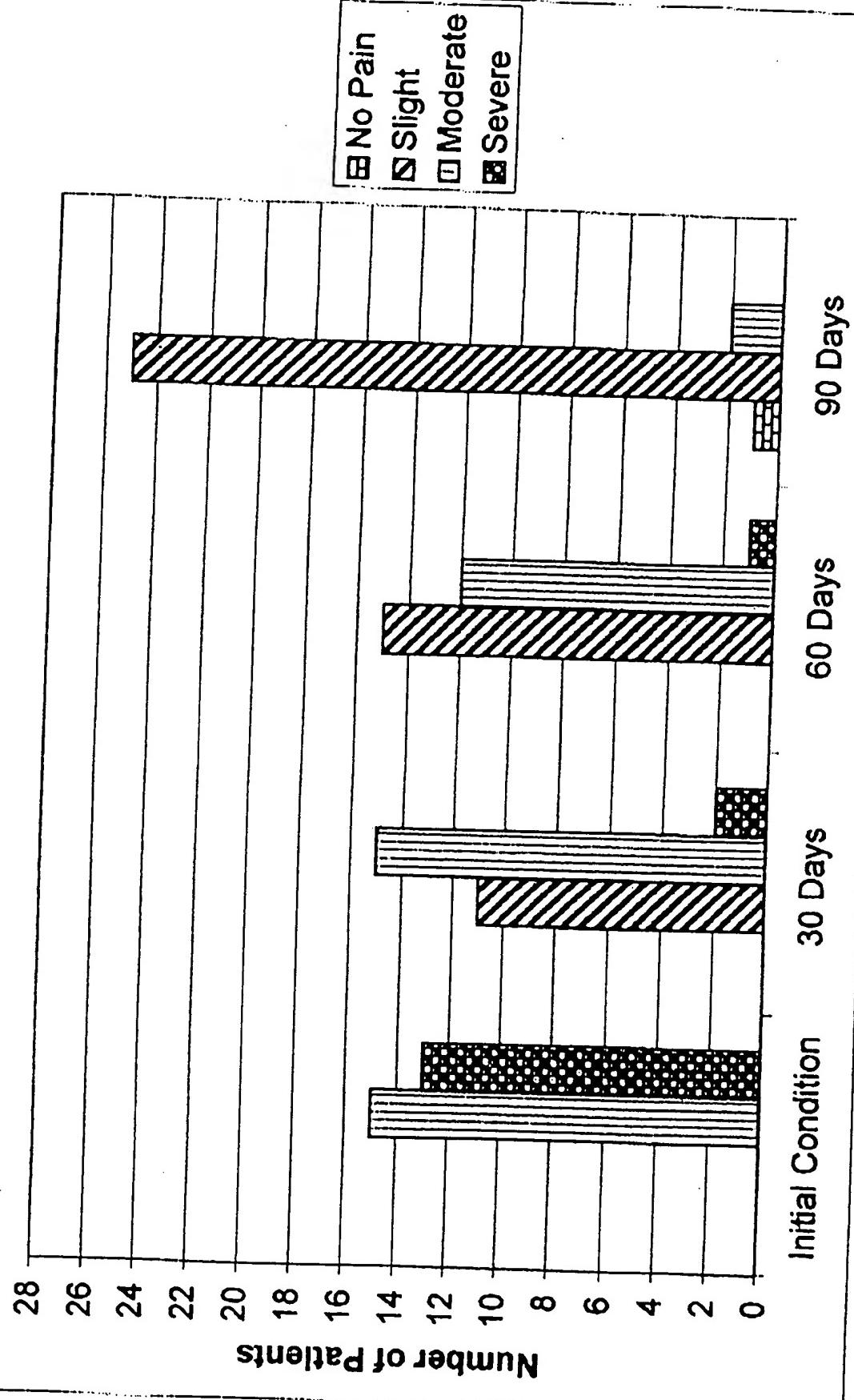

Fig. 1C

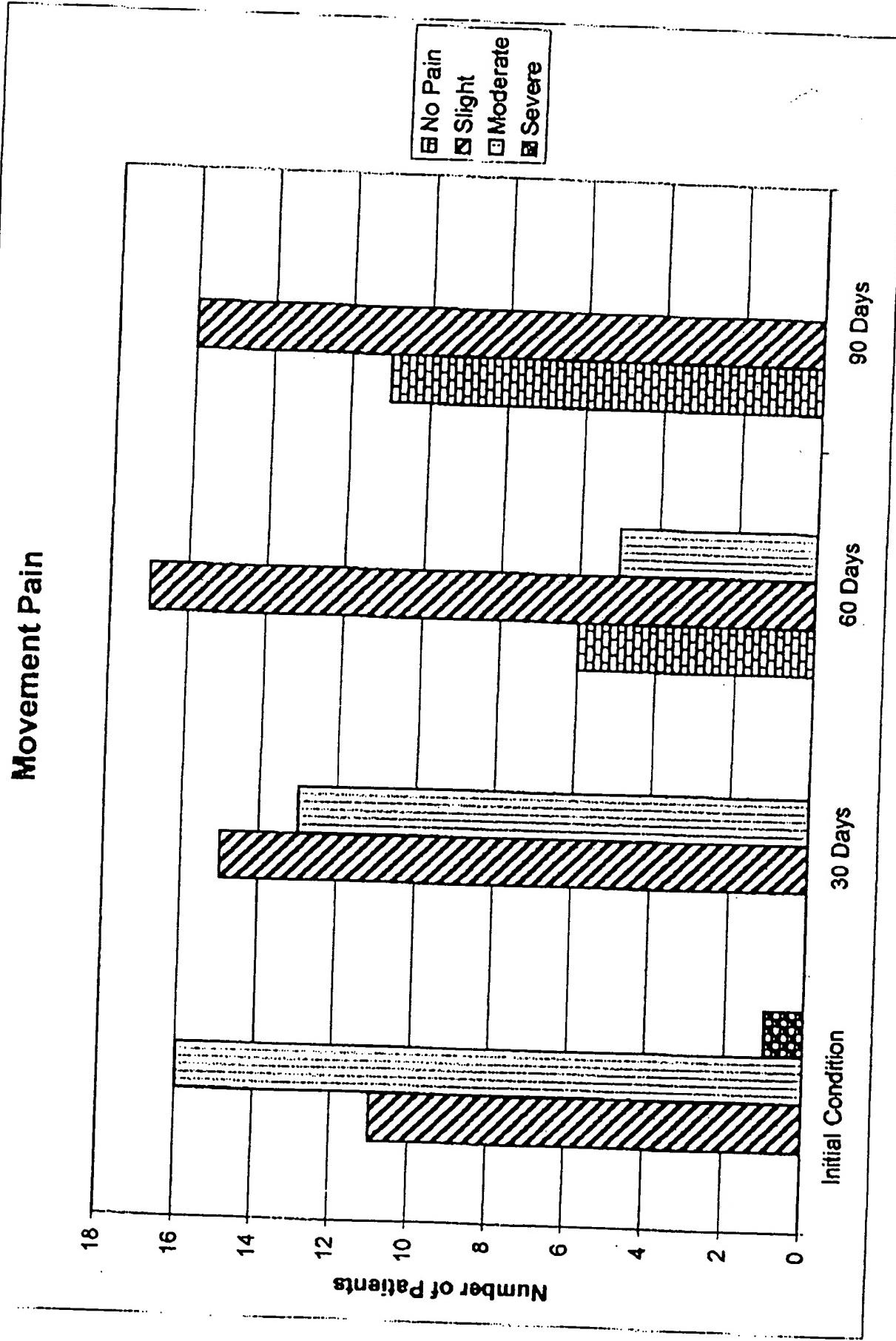

Fig. 2

Tumefaction of Soft Tissue

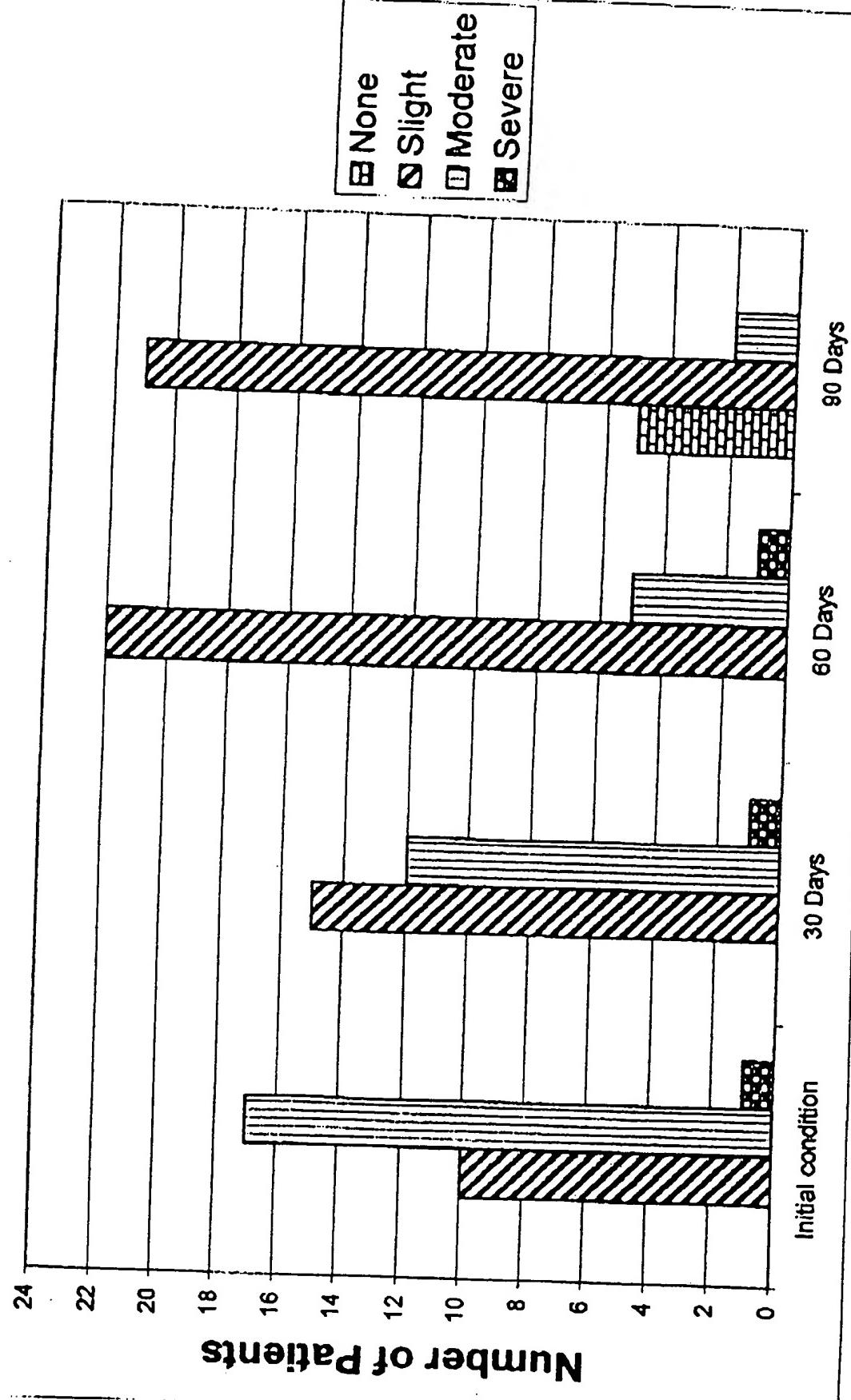

Figure 3



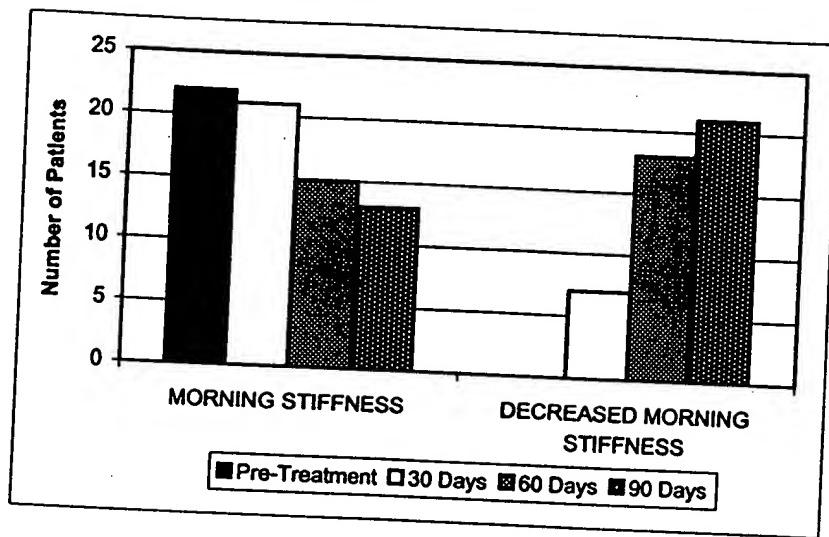

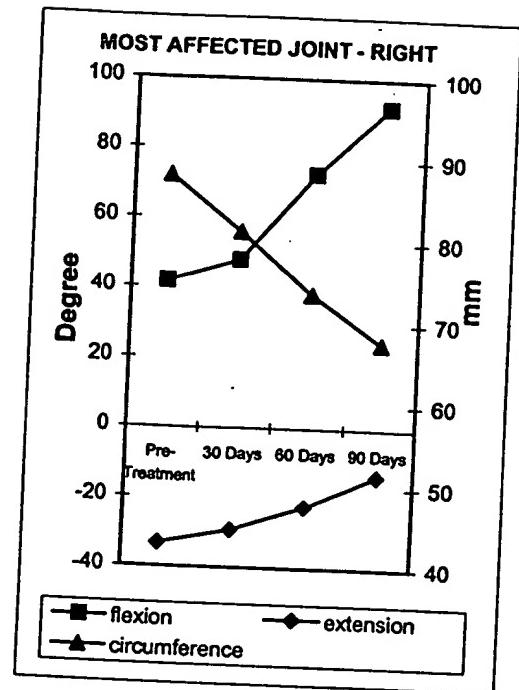

Figure 4

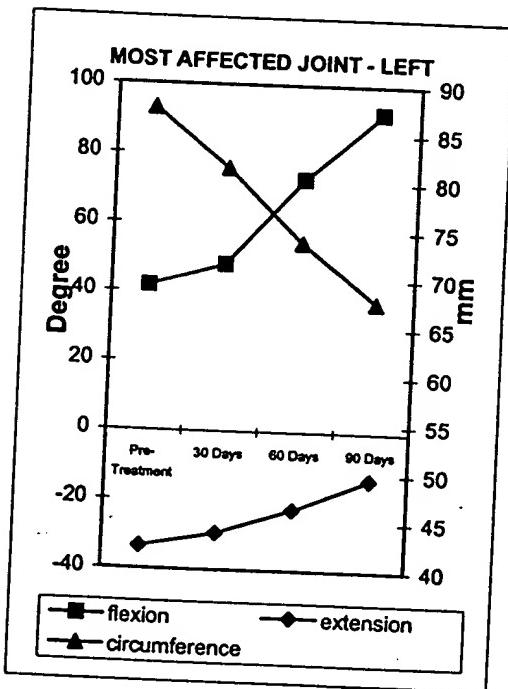

Figure 5

